



Polish Journal of Veterinary Sciences Vol. 21, No. 2 (2018), 405-408

DOI 10.24425/122608

Short communication

Hemorrhagic pneumonia in neonatal minks in Greece concomitant with *Leismania infantum* detection

G. Filioussis¹, E. Petridou¹, D. Papadopoulos¹, E. Karavanis², E. Morgan³, C. Billinis⁴, E. Papadopoulos⁵

 ¹Laboratory of Microbiology and Infectious Diseases, Faculty of Veterinary Medicine, School of Health Science, Aristotle University of Thessaloniki, University Campus, 54124 Thessaloniki, Greece
²Laboratory of Pathology, 3rd Veterinary Hospital of Hellenic Army, Thermi, 57001, Greece
³School of Biological Sciences, University of Bristol, Langford House, Langford, Bristol BS40 5DU, UK
⁴Laboratory of Microbiology and Parasitology, Faculty of Veterinary Medicine, School of Health Sciences, University of Thessaly, Trikalon 224, 43100, Karditsa, Greece
⁵Laboratory of Parasitology and Parasitic Diseases, Faculty of Veterinary Medicine, School of Health Sciences, Aristotle University of Thessaloniki University Campus, 54124 Thessaloniki, Greece

Abstract

In the present study a severe outbreak of hemorrhagic pneumonia (HP) in neonatal minks concomitant with *Leismania infantum* (*L. infantum*) detection is reported. The outbreak took place on a Greek mink farm and affected 1,362 mink kits, with 524 dying. Macroscopic lesions of 14 necropsied affected kits were confined to the respiratory system with dark red, consolidated lung lobes and to the small intestine with severe, acute, hemorrhagic and necrotic enteritis. Microscopic examination of lung sections revealed severe hemorrhagic pyogranulomatous pneumonia. Bacteria were obtained in pure culture from the lungs of all necropsied animals and were confirmed as *Pseudomonas aeruginosa* (*P. aeruginosa*). Three out of 14 (21.4%) animals were positive for the presence of *L. infantum* DNA. The outbreak was attributed to the infection of minks with *P. aeruginosa*, possibly as a consequence of being immuno-suppressed by *L. infantum* co-infection and the implications of this interaction on HP disease outcome.

Key words: mink, hemorrhagic pneumonia, *Pseudomonas aeruginosa, Leismania infantum,* Greece

Correspondence to: G. Filioussis, e-mail: georgefilious@vet.auth.gr



Introduction

Hemorrhagic pneumonia (HP) in mink was considered as an acute and fatal disease caused by Pseudomonas aeruginosa (P. aeruginosa) (Knox B 1953). Furthermore studies reported that clinical outbreaks of this type of pneumonic disease in farmed mink could also be associated with hemolytic strains of Escherichia coli (E. coli) (Salomonsen et al. 2013). So far HP research has considered only a single or a limited number of parameters There is thus an urgent that needs to conduct more ambitious researches especially on co-infections of P. aeruginosa/E. coli in minks in different environments.

Leismania infantum (L. infantum) is the etiologic agent of visceral leishmaniosis (VL) a chronic infectious zoonosis that is endemic in Mediterranean Countries. Leismania infantum kinetoplast DNA was recently detected by molecular methods in an increasing number of wild animals including minks (Del Río et al. 2014) by PCR and DNA sequencing. The region is at the northern periphery of Leishmania infantum endemic Iberian Peninsula and infection in the dog (reservoir. However, little is known about the clinical manifestation of Leismania infections in mustelidae.

Studies suggest that very complex mechanisms involving dysregulation of host immune responses contribute to Leishmania-mediated immune activation and pathogenesis of different infectious diseases. In respect to this, we herein describe a severe outbreak of HP in neonatal farmed minks in Greece concomitant with L. infantum detection.

Materials and Methods

In April 2015 diseased neonatal minks for gross pathological, histopathological and microbiological ex-amination were collected from a farm located in Greece. The farm housed 2,000 dams and 9,200 kits in wire pens with nest boxes that were elevated off the ground. The farming conditions were excellent. Selection of the farm for further studies was done based on the clinical course that suggested HP occurrence. Fourteen diseased kits were euthanized and a necropsy was performed within the hour. Specimens of the lungs from each kit were fixed in 10% neutral buffered formalin, embedded in paraffin wax, and 5-µm-thick sections prepared by microtome and subsequently stained with hematoxylin and eosin. In parallel, samples of lungs were cultured on MacConkey agar (CM0507, Oxoid Limited Wade Road, Basingstoke Hants, RG248PW, England) aerobically at 37°C, and on Columbia agar plus 5% sheep blood (ref. 43041, bioMérieux Marcy l'Etoileb376, chemin de l'Orme, 69280 Marcy l'Etoile), aerobically and in an atmosphere that contained 5% CO₂ at 37°C. Fourteen non-lactose fermented bacterial colonies, one per animal, were randomly selected for the following analysis: oxydase test, and species identification with polymerase chain reaction (Gholami et al. 2016). Moreover, total genomic DNA was extracted from the brain, liver, and spleen samples using a commercially available DNA extraction kit (NucleoBond PC100 kit, Macherey--Nagel GmbH Co KG, Düren, Germany) according to the manufacturer's protocol. The DNA samples were analyzed by ITS-1-nested PCR for L. infantum detection (Leite et al. 2010) and by a semi-nested PCR for Toxoplasma gondii detection (Zheng et al. 2016)

Results and Discussion

The 14 necropsied animals shared the same macroscopic lesions and histological findings. Gross lesions were confined to the respiratory system and to the small intestine. The lung lobes were dark red in color and consolidated. Severe, acute, hemorrhagic and necrotic enteritis was prominent upon opening the carcass. Microscopic examination revealed severe acute hemorrhagic pyogranulomatous interstitial pneumonia which was characterized by a thickening of the alveolar walls due to inflammatory infiltration composed of neutrophils, macrophages and lesser numbers of lymphocytes, accompanied by hemorrhages, alveolar edema and sporadic perivascular lymphocytic aggregates (Fig.1). After 48 hours of incubation, non-lactose fermented and oxidase positive colonies were obtained in pure culture from all the specimens cultured on MacConkey agar. Fourteen bacterial isolates (one per animal), were identified by PCR as P. aeruginosa. Three out of 14 (21.4%) animals were positive for the presence of L. infantum DNA. In contrast, T. gondii DNA was not detected in any of the examined samples.

Clinical problems at the farm started to emerge once the kits were 7 to 14 days old. The clinical course was identified as detection of dead animals, in most of the cases with blood around nostrils and mouth. Overall, the disease occurred in 1,362 (14.8%) kits; 524 (38.5%) of them died over a 2-week period. In contrast dams were unaffected and showed no signs of the disease. Undoubtedly the results confirmed HP diagnosis due to P. aeruginosa. Although the dams on the farm had been vaccinated against P. aeruginosa, maternal antibodies obviously did not offer enough protection to the kits. With respect to this, the failure of the routine vaccination as well as the severity of the pneumonic disease might be attributed to immunosuppression caused by L. infantum.

www.czasopisma.pan.pl



Hemorrhagic pneumonia in neonatal minks ...

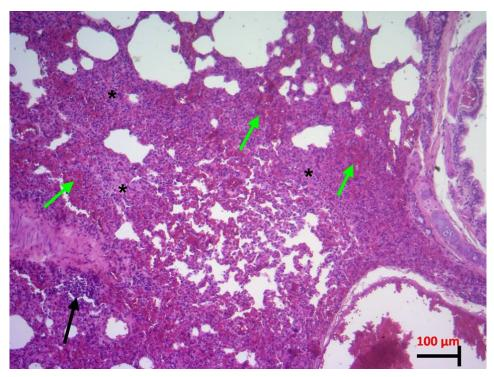

Fig. 1. Microscopic examination of hematoxylin and eosin–stained lung sections revealed severe acute hemorrhagic pyogranulomatous interstitial pneumonia which was characterized by a thickening of the alveolar walls due to inflammatory infiltration composed of neutrophils, macrophages and lesser numbers of lymphocytes (asterisks), accompanied by hemorrhages (green arrows), alveolar edema and sporadic perivascular lymphocytic aggregates (black arrow).

Whether outbreaks of HP on mink farms are related to other infectious factors has not been widely investigated. Long and Gorham (1980)focal necrosis, and widespread inflammation and necrosis. Secondary lesions of peracute hemorrhage and necrosis were the result of bacterial spread via the airways. Invasion of vessel walls by P aeruginosa was a terminal event and was secondary to bacillary invasion and necrosis of adjacent tissues. Regional (lymphatic reported more serious lesions of HP in mink that were co infected with Aleutian disease virus (ADV). Secondary lesions of peracute hemorrhage and necrosis were the result of bacterial spread via the airways. Invasion of vessel walls by *P aeruginosa* was a terminal event and was secondary to bacillary invasion and necrosis of adjacent tissues. Additionally Honda et al. (1977) described a statistically significant relation among the highest mortality occurring on the farm and the highest prevalence of antibodies against ADV. It is well documented that like ADV, Leishmania also modulates host immunity in ways that may affect the detection, pathogenesis and prognosis of other infections agents (Ezra et al. 2010). Based on the results of these previous studies we conclude that further research is necessary especially on the pathogenesis of P. aeruginosa/L .infantum co-infection and the implications of this interaction on HP disease outcome.

References

- Del Río L, Chitimia L, Cubas A, Victoriano I, De la Rúa P, Gerrikagoitia X, Barral M, Muñoz-García CI, Goyena E, García-Martínez D, Fisa R, Riera C, Murcia L, Segovia M, Berriatua E (2014) Evidence for widespread *Leishmania infantum* infection among wild carnivores in *L. infantum* periendemic northern Spain. Prev Vet Med 113: 430-435.
- Ezra N, Ochoa MT, Craft N (**2010**) Human immunodeficiency virus and leishmaniasis. J Glob Infect Dis 2: 248-257.
- Gholami A, Majidpour A, Talebi-Taher M, Boustanshenas M, Adabi M (2016) PCR-based assay for the rapid and precise distinction of *Pseudomonas aeruginosa* from other Pseudomonas species recovered from burns patients. J Prev Med Hyg 57: E81- 85.
- Honda E, Homma JY, Abe C, Tanamoto K, Noda H, Yanagawa R (1977) Effects of the common protective antigen (OEP) and toxoids of protease and elastase from Pseudomonas aeruginosa on protection against hemorrhagic pneumonia in mink. Zentralbl Bakteriol Orig A 237: 297-309.
- Knox B (1953) Pseudomonas aeruginosa som arsag til enzootiske infektioner hos mink (Pseudomonas aeruginosa as the cause of enzootic infections in mink). Nord Vet Med 5: 731.
- Leite RS, Ferreira Sde A, Ituassu LT, de Melo MN, de Andrade AS (2010) PCR diagnosis of visceral leishmaniasis in asymptomatic dogs using conjunctival swab samples. Vet Parasitol 170: 201-206.
- Long GG, Gallina AM, Gorham JR (1980) Pseudomonas

www.czasopisma.pan.pl



pneumonia of mink: pathogenesis, vaccination, and serologic studies. Am J Vet Res 41: 1720-1725.

- Salomonsen CM, Boye M, Høiby N, Jensen TH, Hammer AS (2013) Comparison of histological lesions in mink with acute hemorrhagic pneumonia associated with *Pseudomonas aeruginosa* or *Escherichia coli*. Can J Vet Res 77: 199-204.
- Zheng WB, Zhang XX, Ma JG, Li FC, Zhao Q, Huang SY, Zhu, X-Q (**2016**) Molecular Detection and Genetic Characterization of *Toxoplasma gondii* in Farmed Minks (Neovison vison) in Northern China by PCR-RFLP. PLoS One 11: e0165308.